Criteria for success of implant treatment

Occlusal Plane
Same Level, Inclination



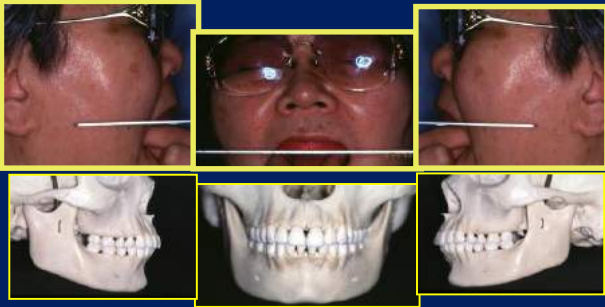

Occlusal Contacts
Equilibration

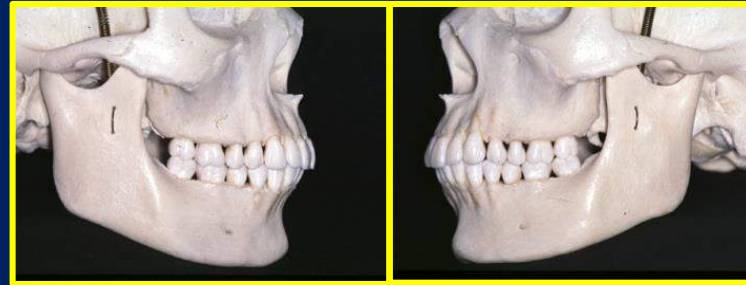

Dental Arch
Symmetrical Arch



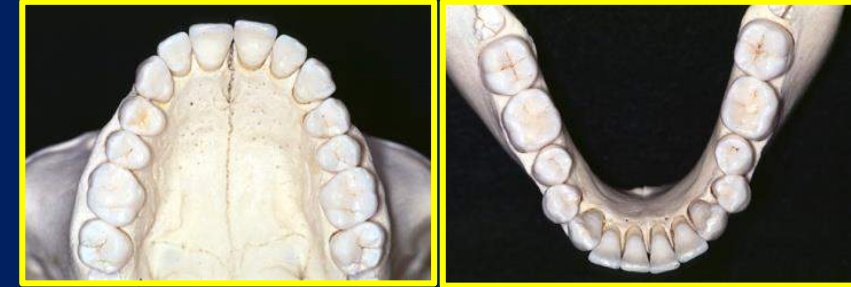

④ Occlusal reconstruction standard

Masticatory Movements
Straight Forward, Symmetry



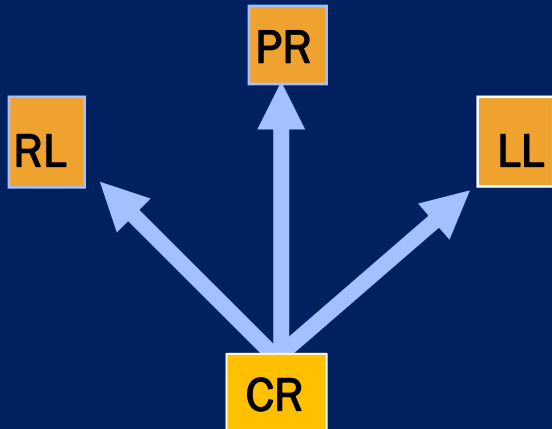

Smile Line
Tooth Axis, Parallel to Lip



Type of Occlusion
Mutually Protected Occlusion

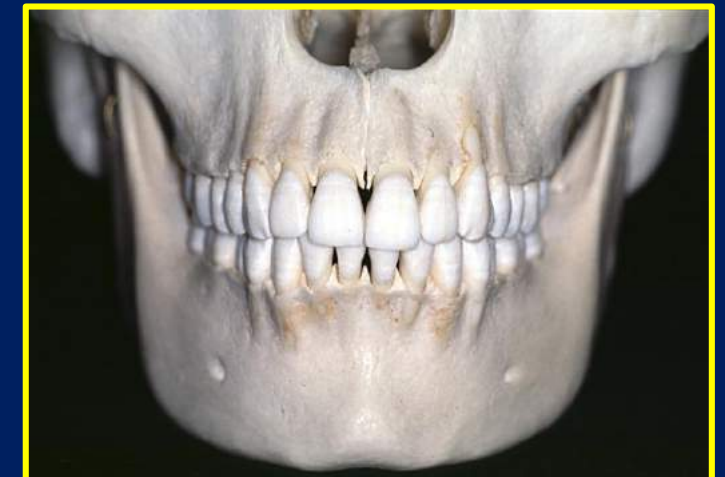

Visualizing Standard Coordinates



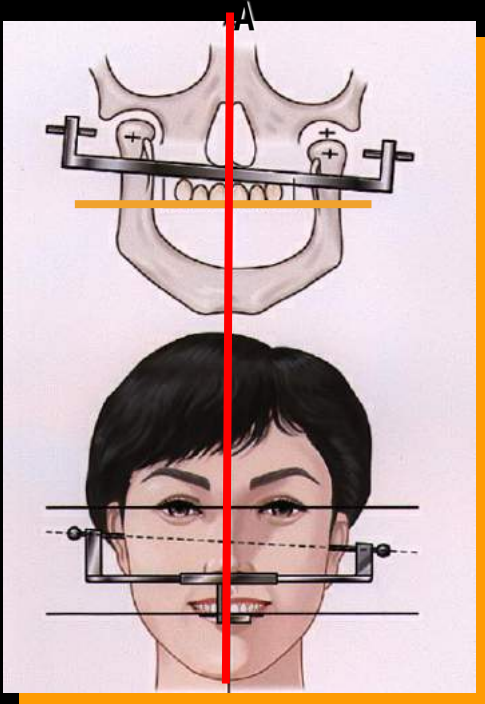

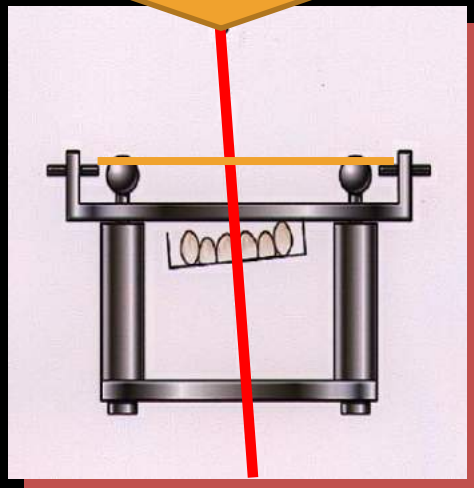

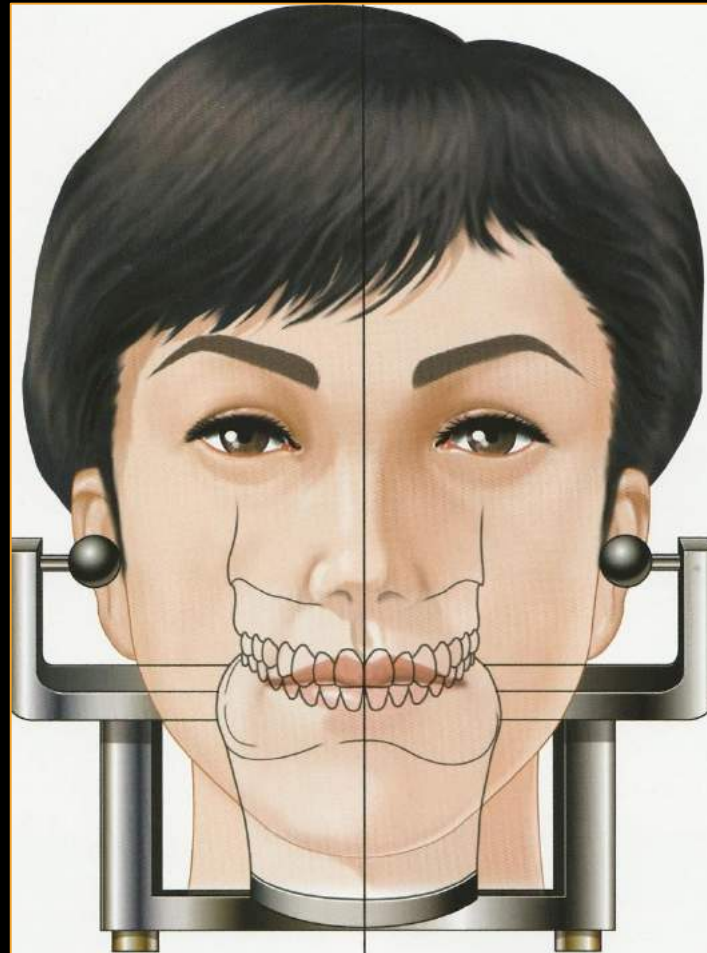

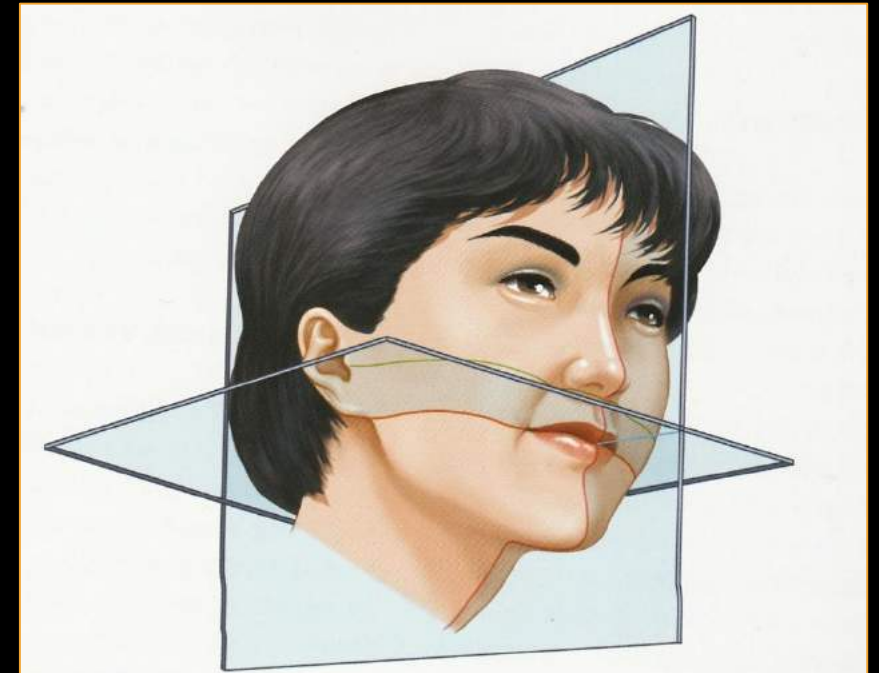

1. Vertical Coordinate
2. Horizontal Coordinate
3. Sagittal Coordinate
4. Lateral Coordinate
5. Mesio-Distal Coordinate

Visualizing Standard Coordinates

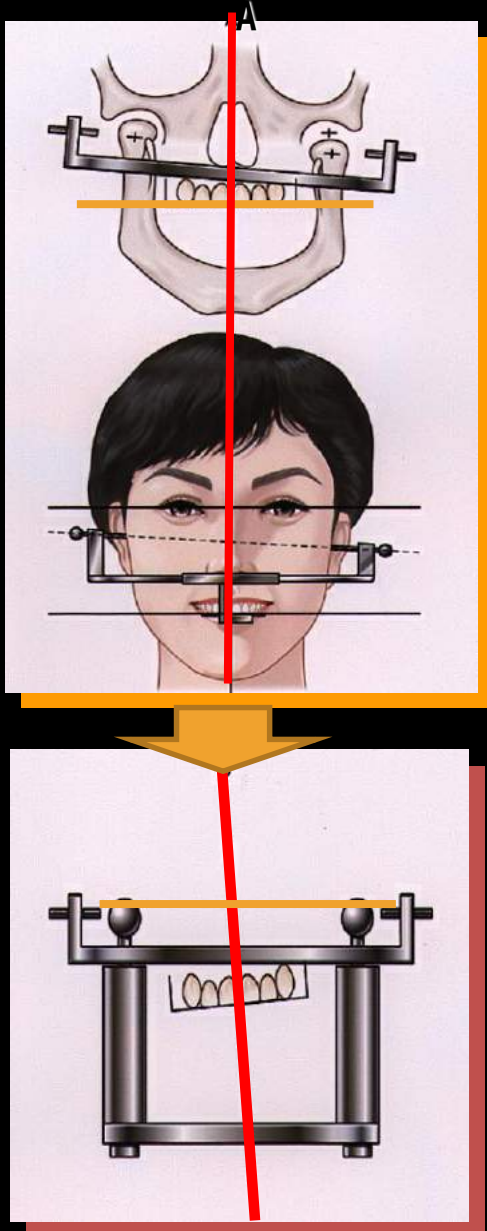

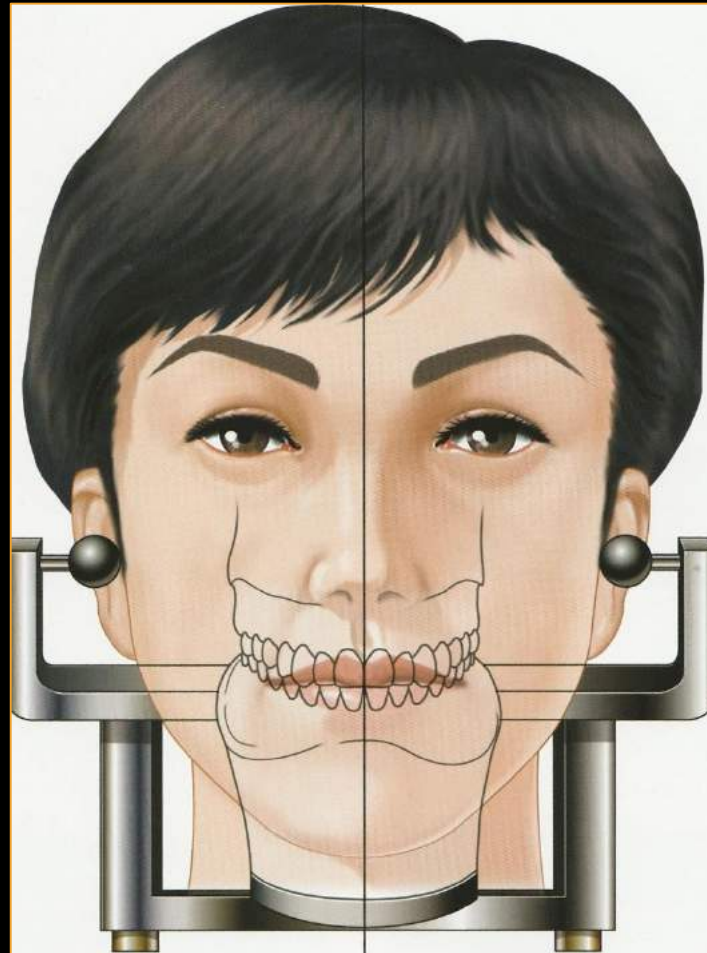

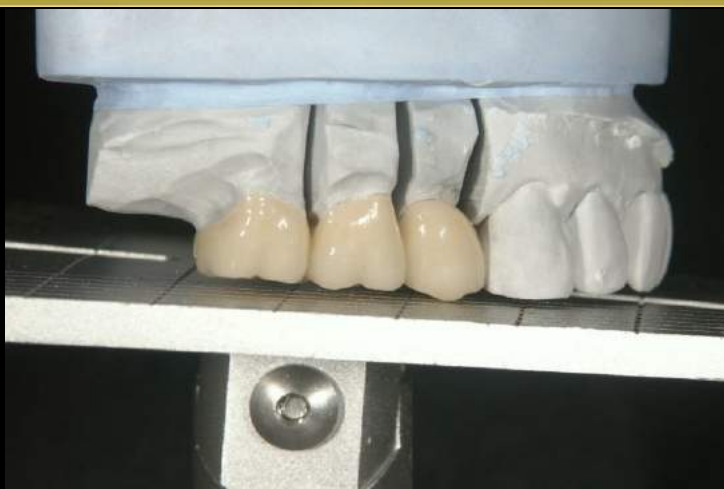

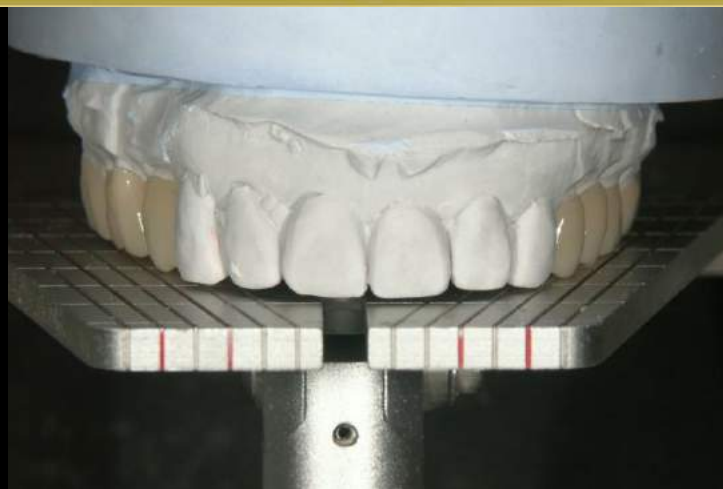

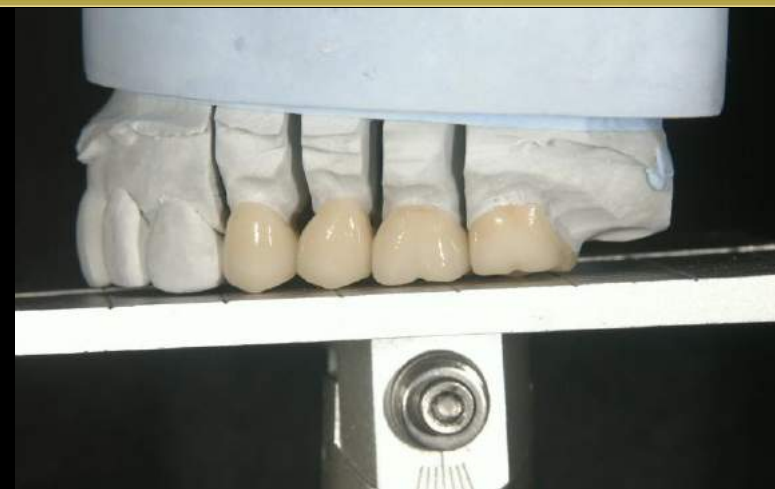

Adjustable Condylar Guidance by F.G.P technique



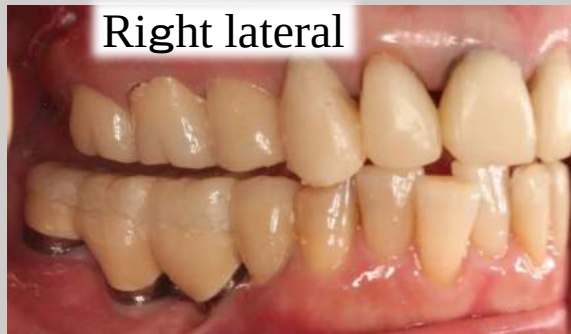

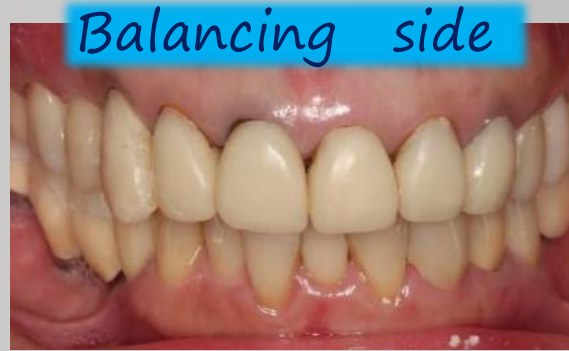

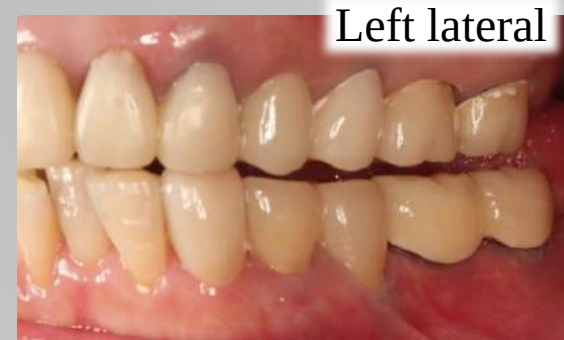

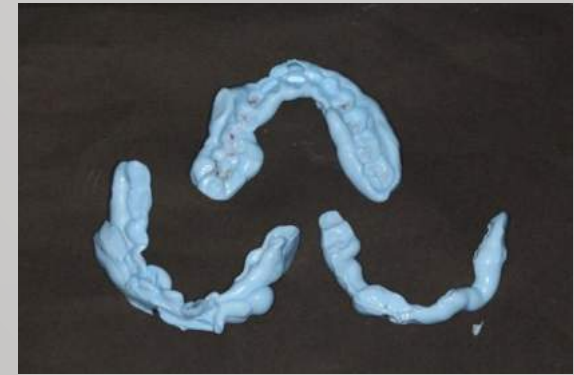

Sagittal Condylar Path

Lateral Condylar Path





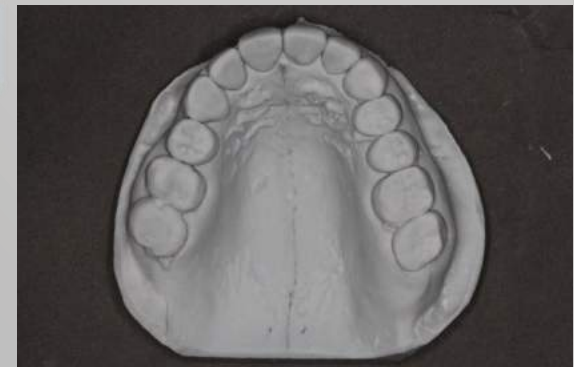

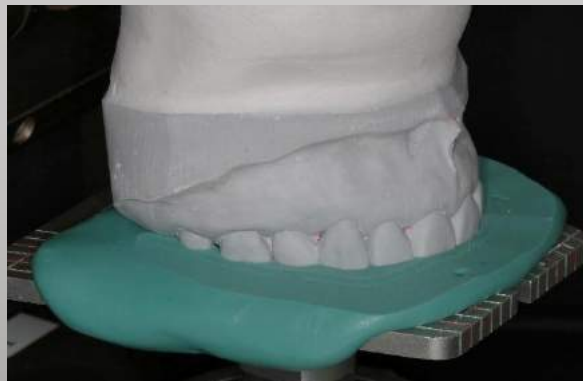

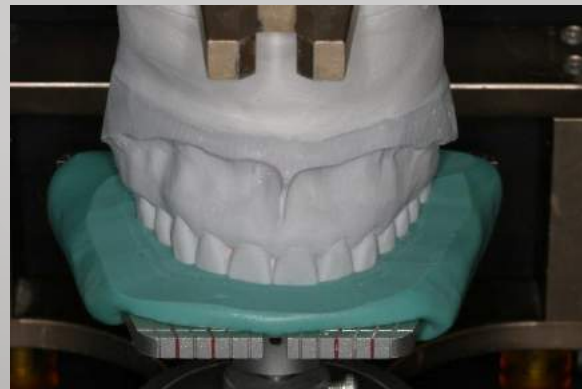

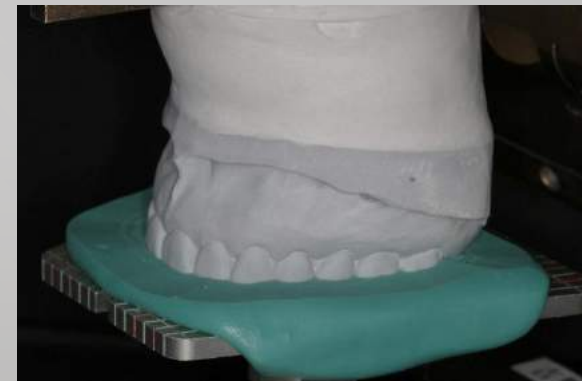

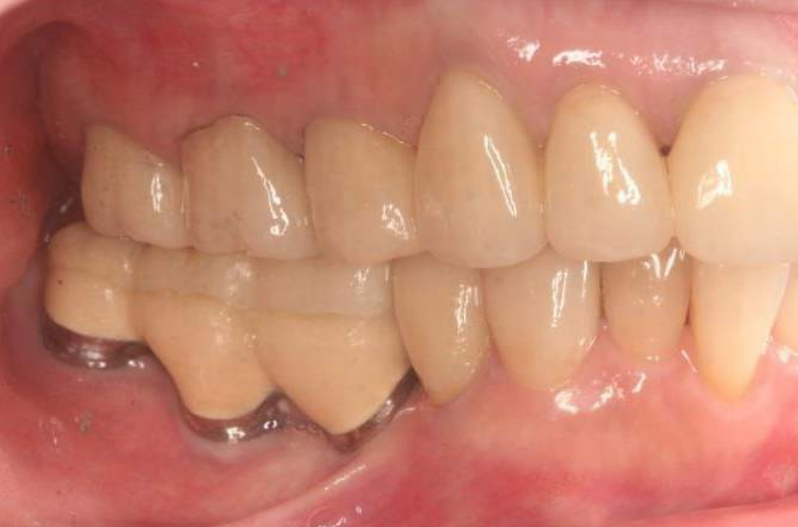

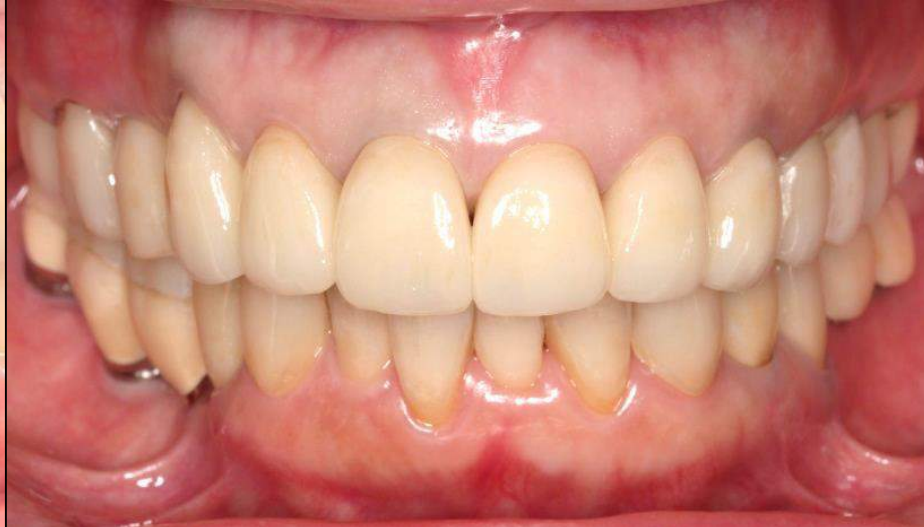

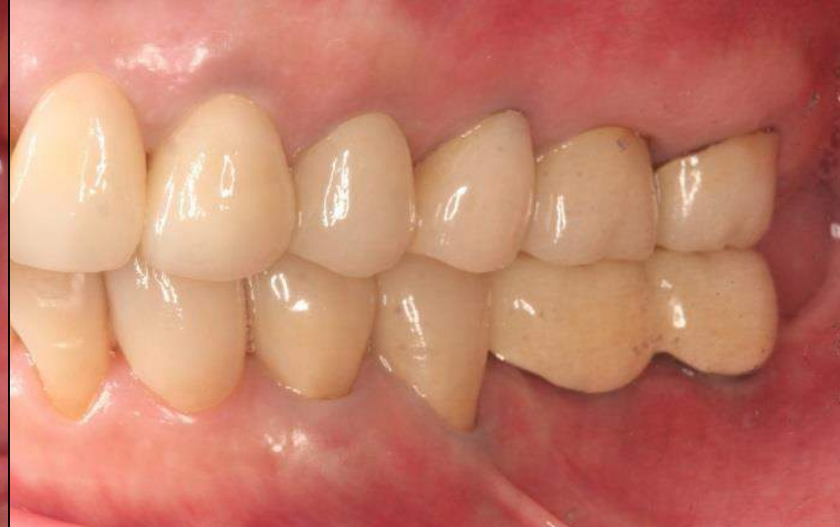

Final restoration 2014.10







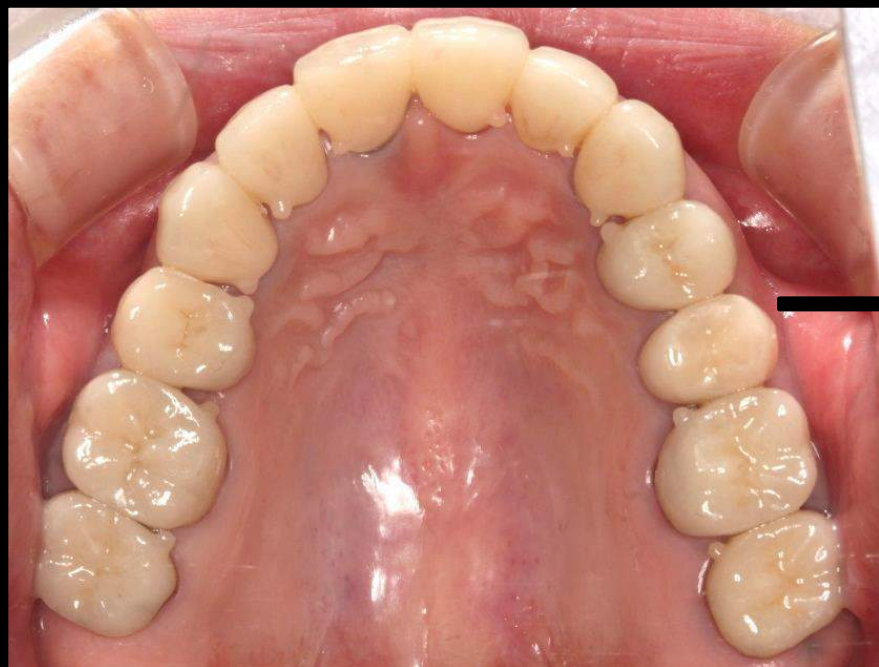

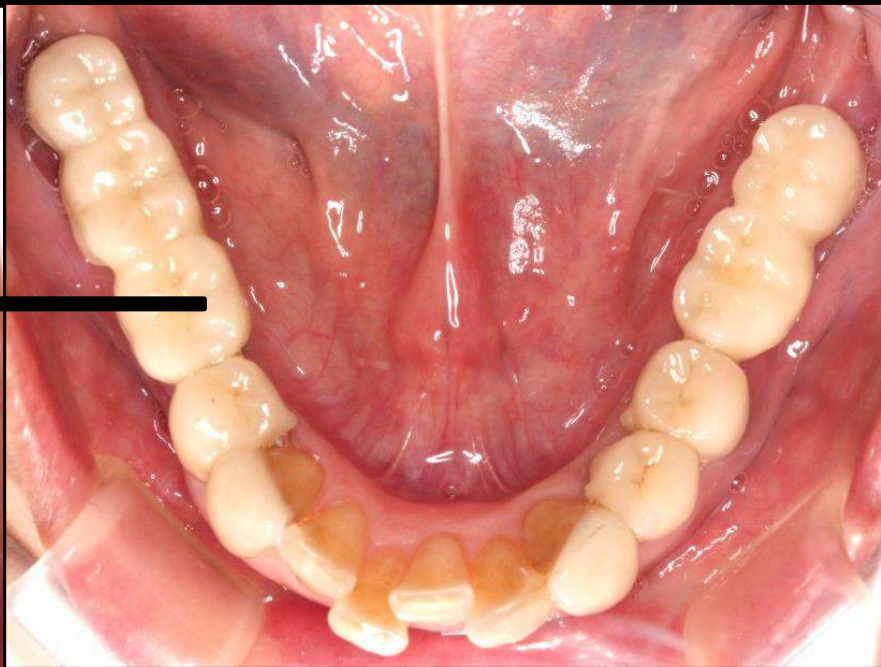

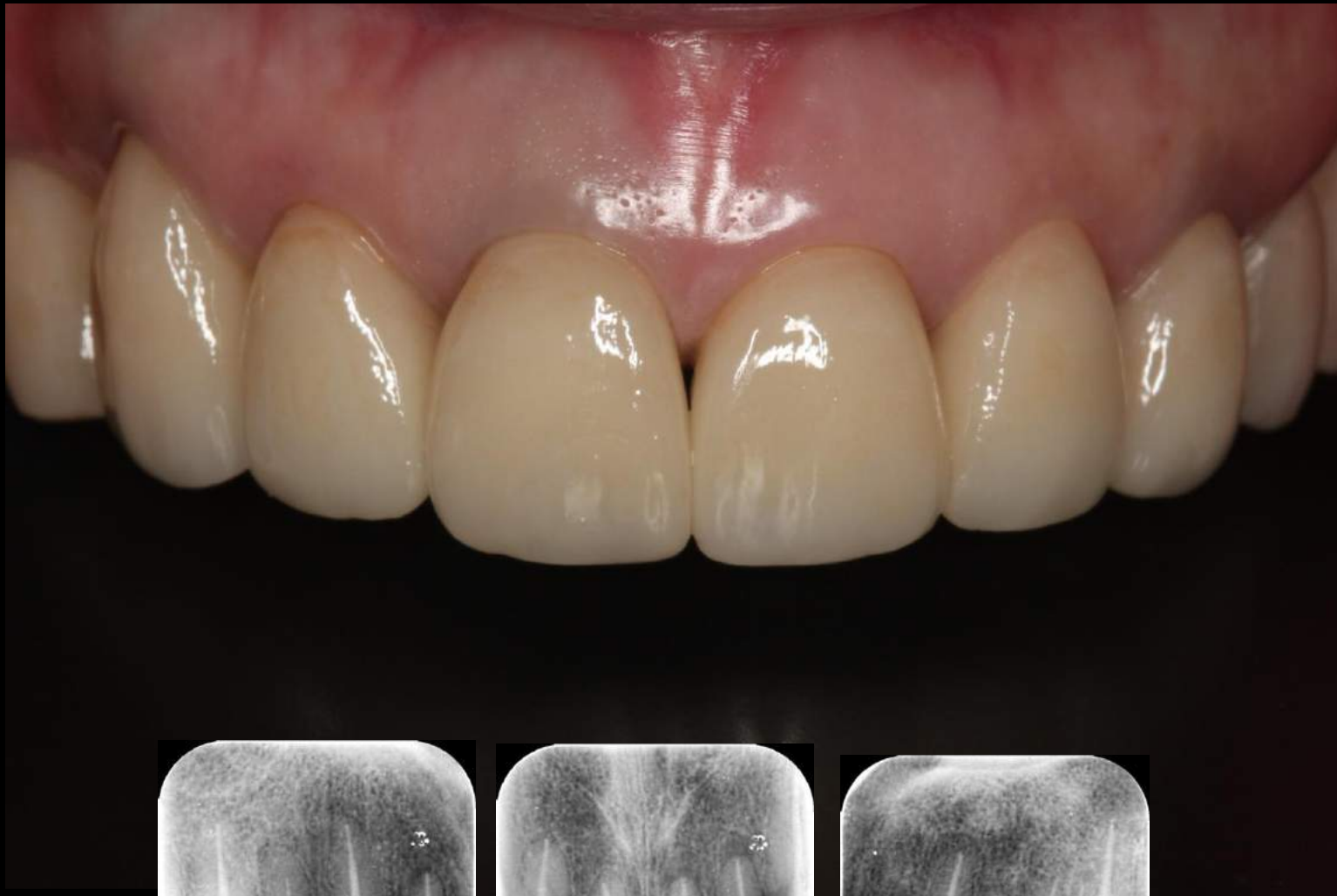

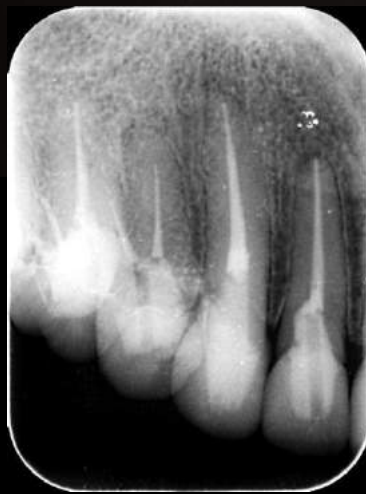

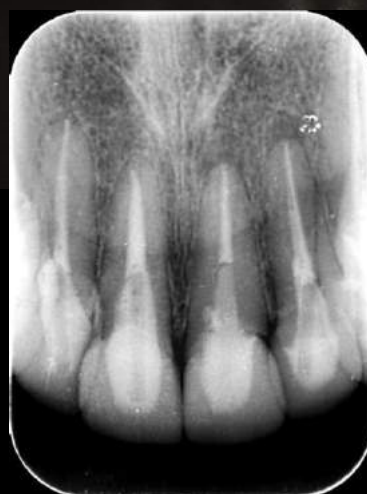

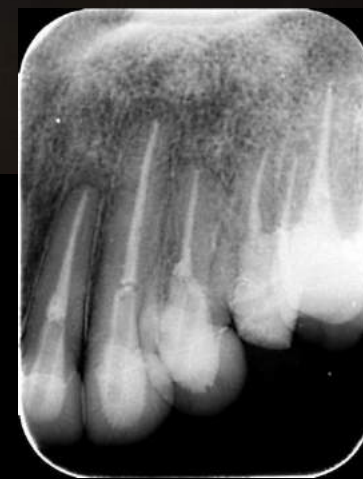

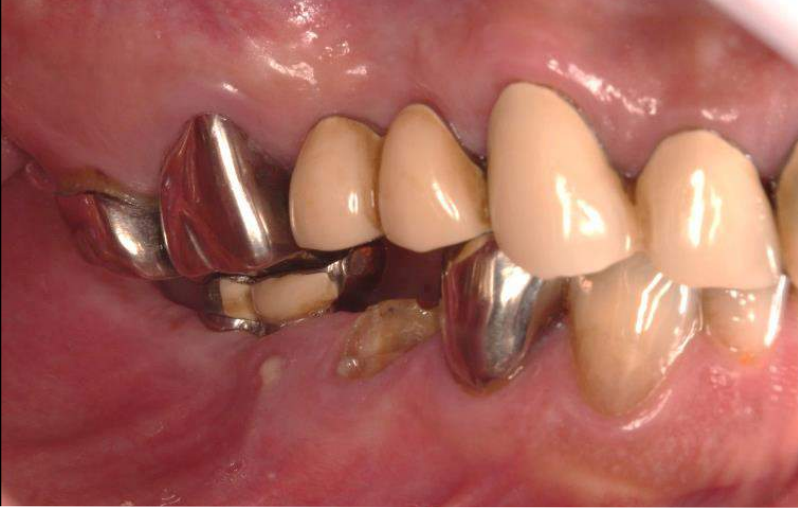

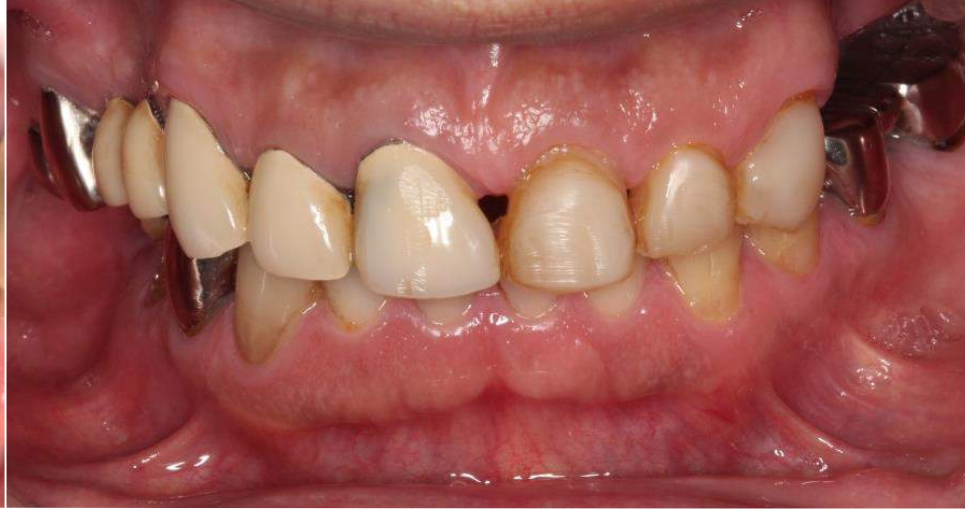

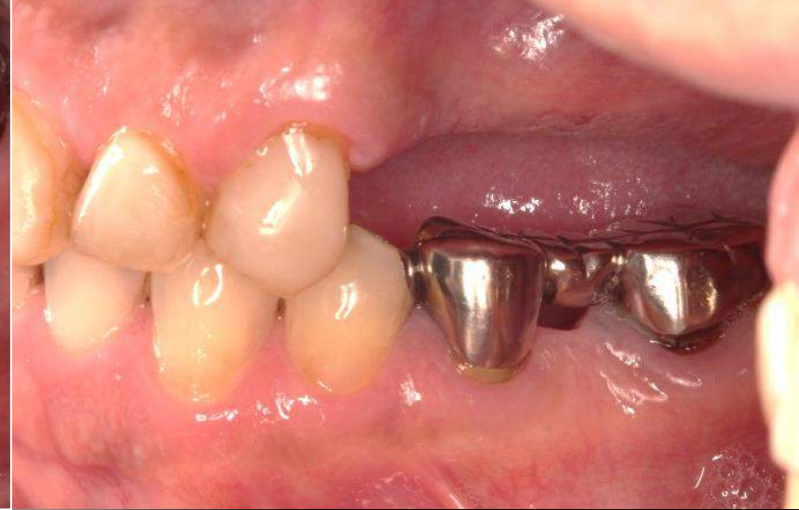

First visit 2013.1.31.



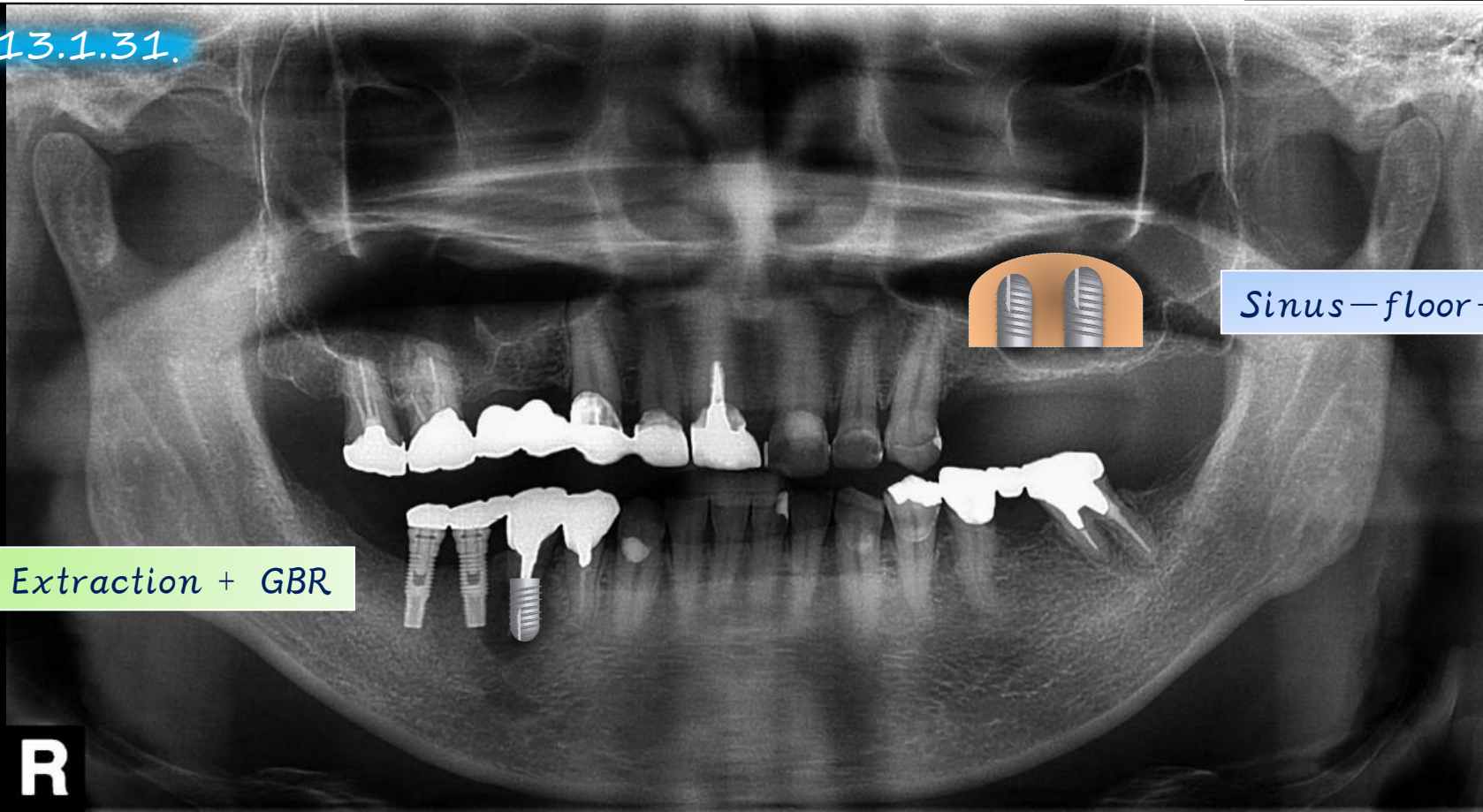

Sinus—floor—elevation

Extraction + GBR

R



Yoshino Dental Clinic







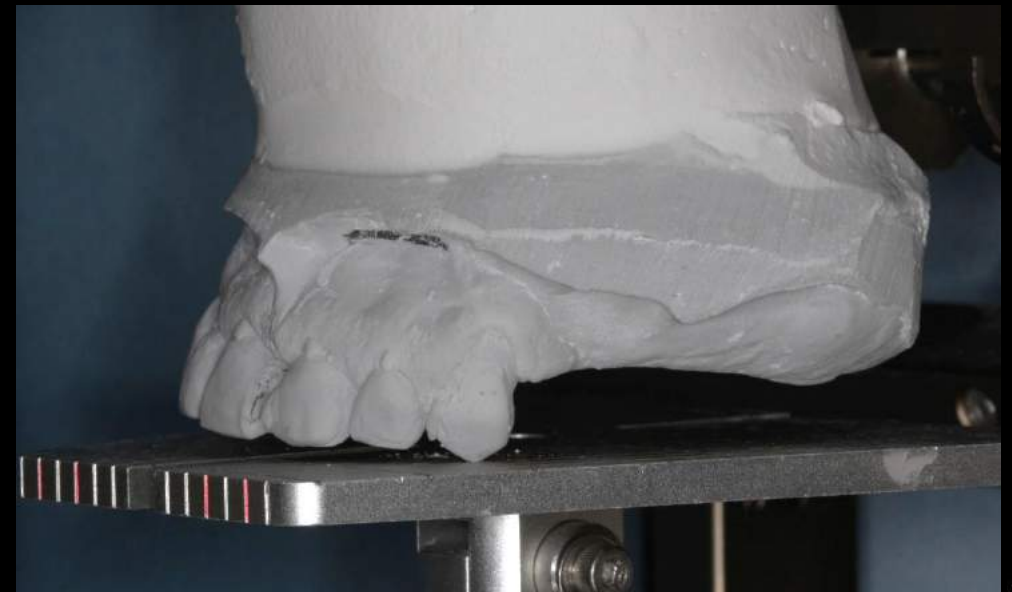

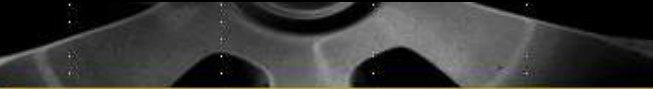

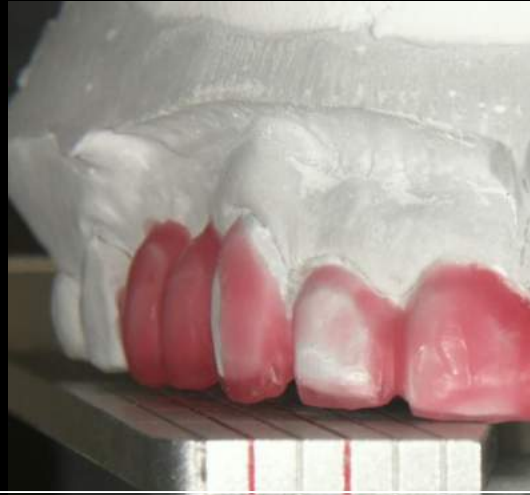

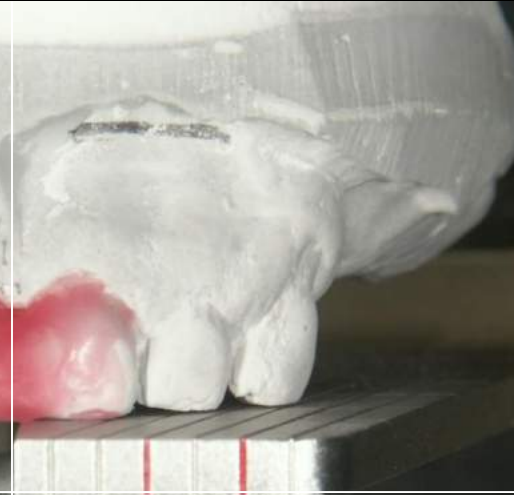

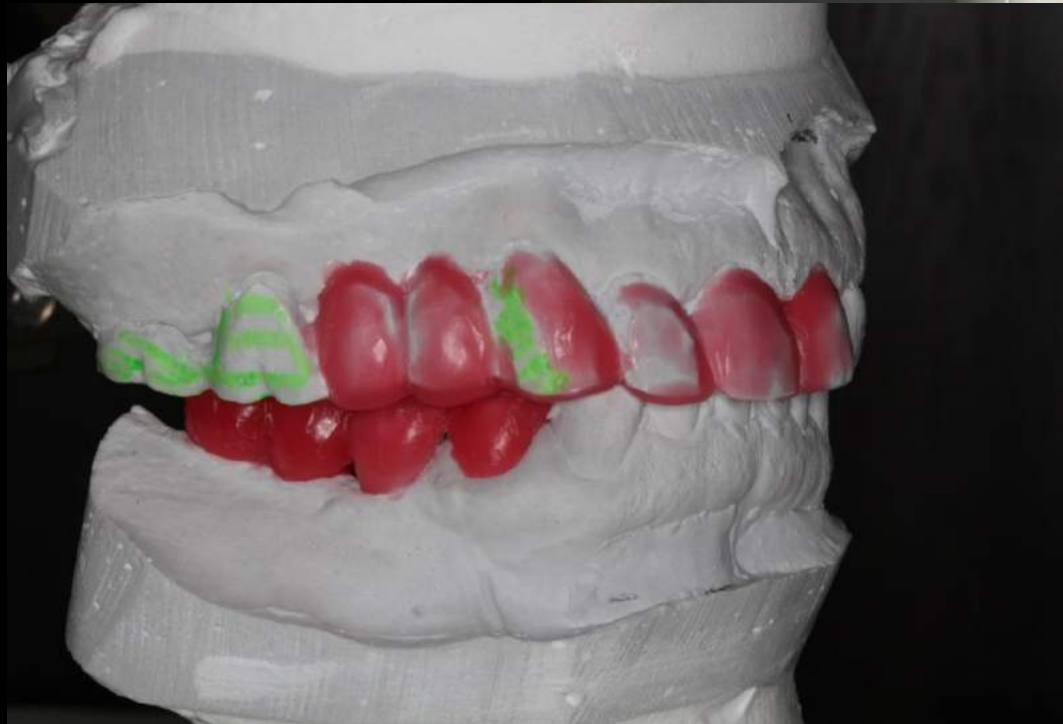

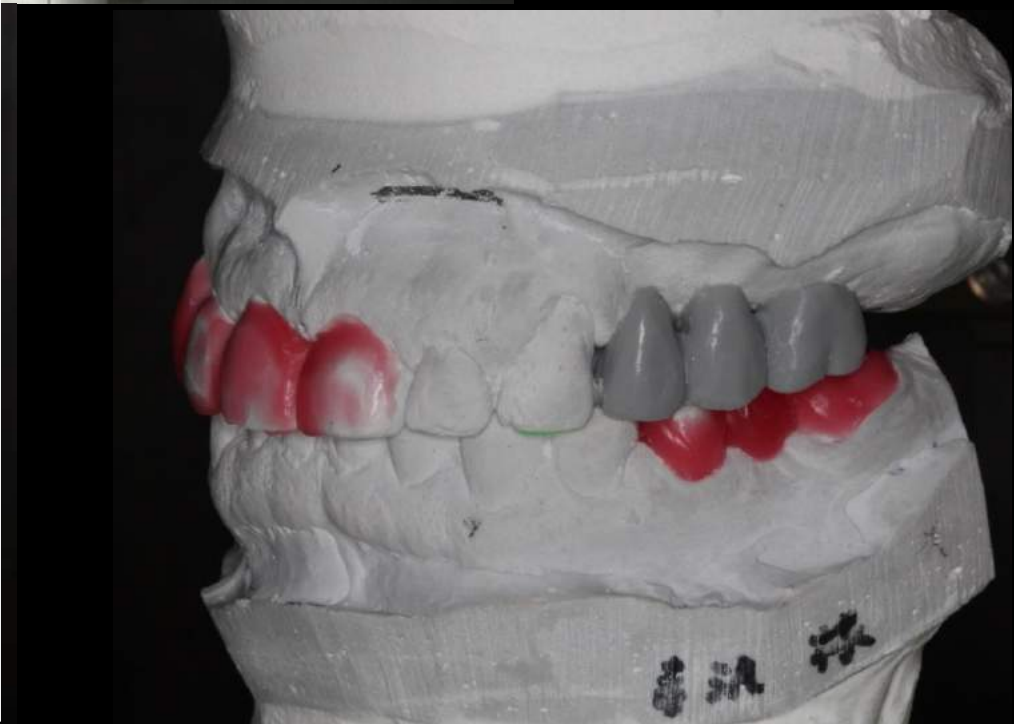

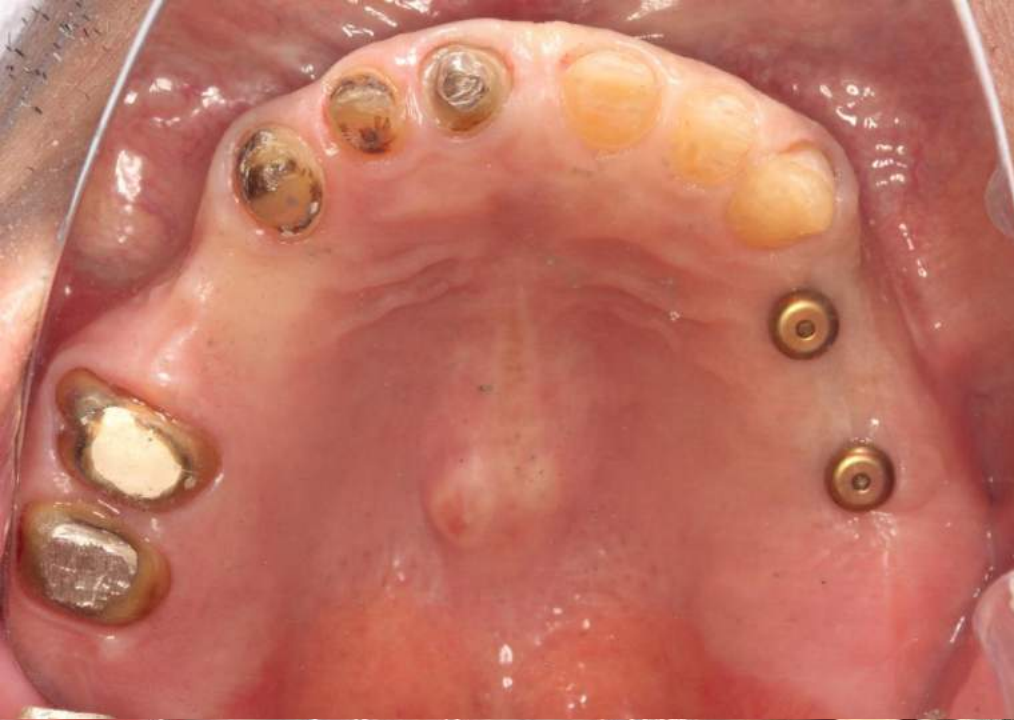

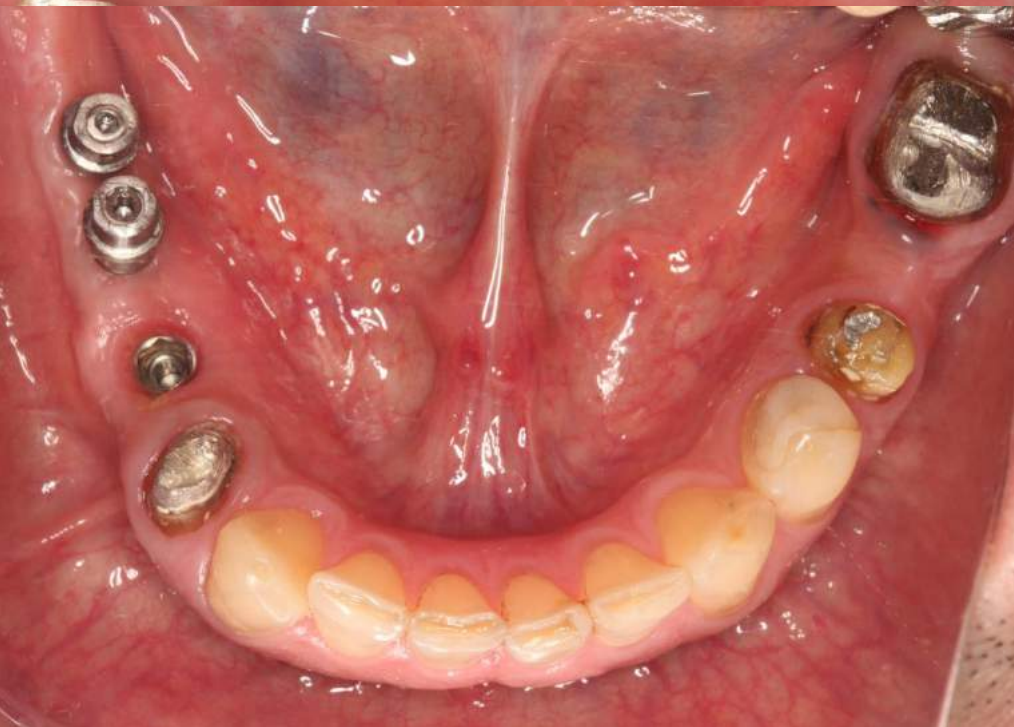

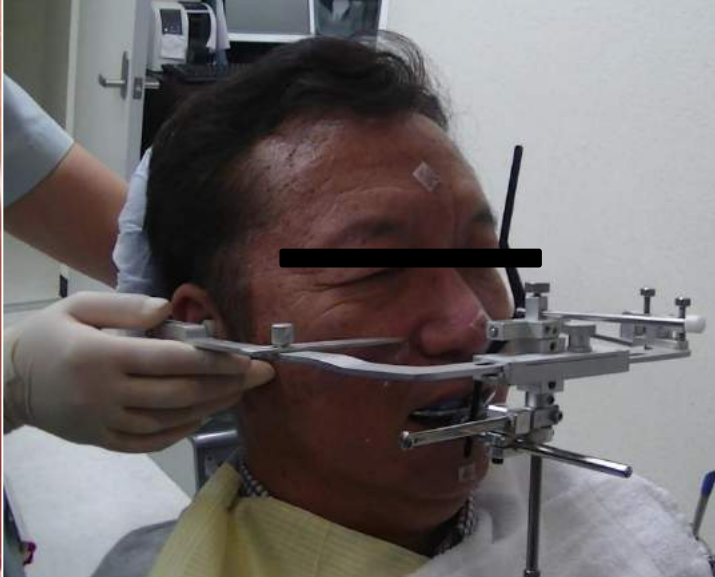

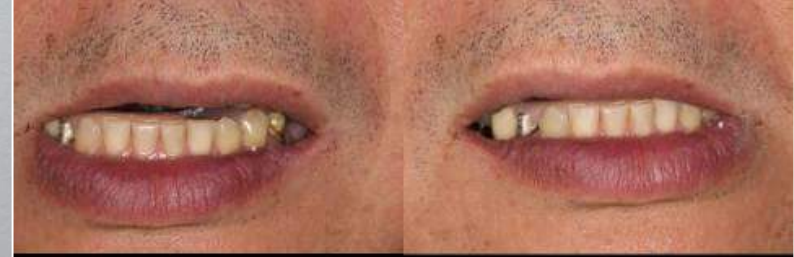

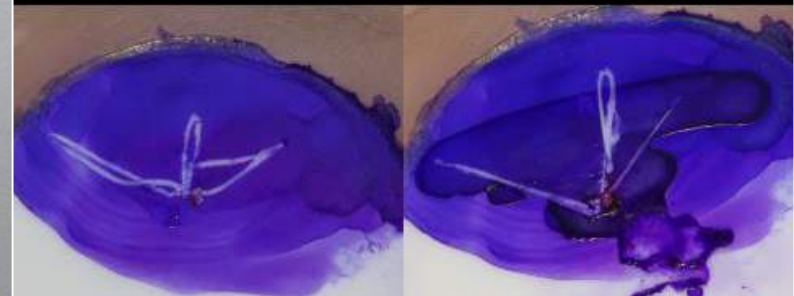

Yoshino Dental Clinic



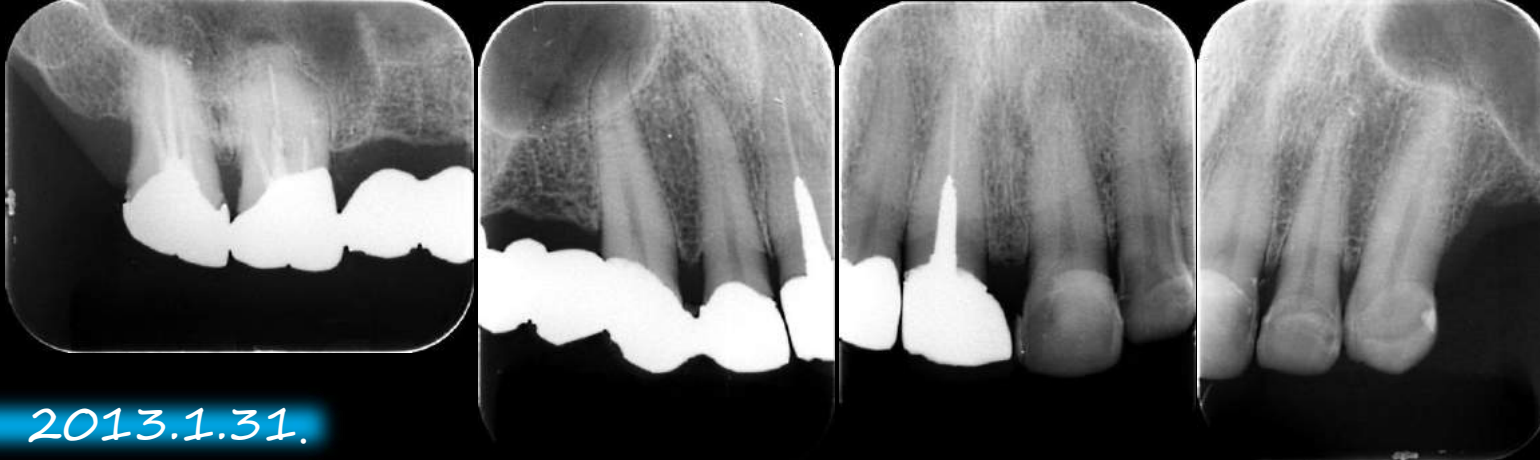

First visit 2013.1.31.



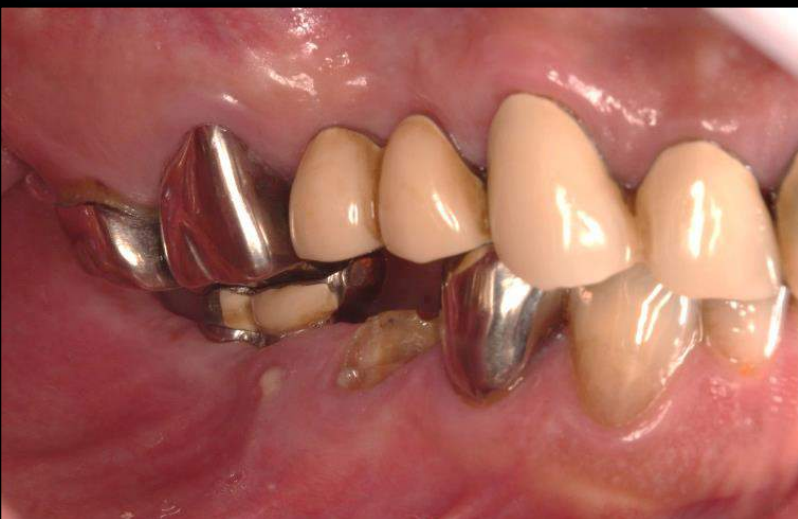

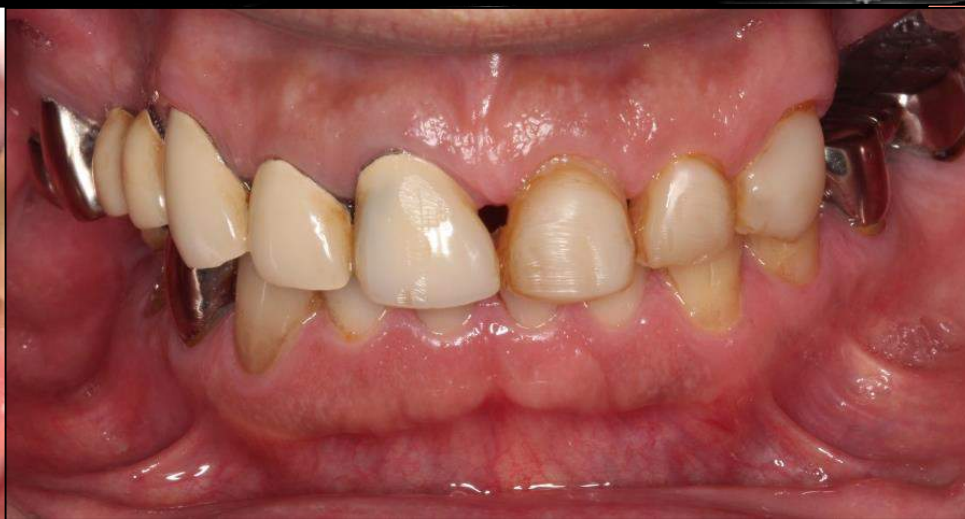

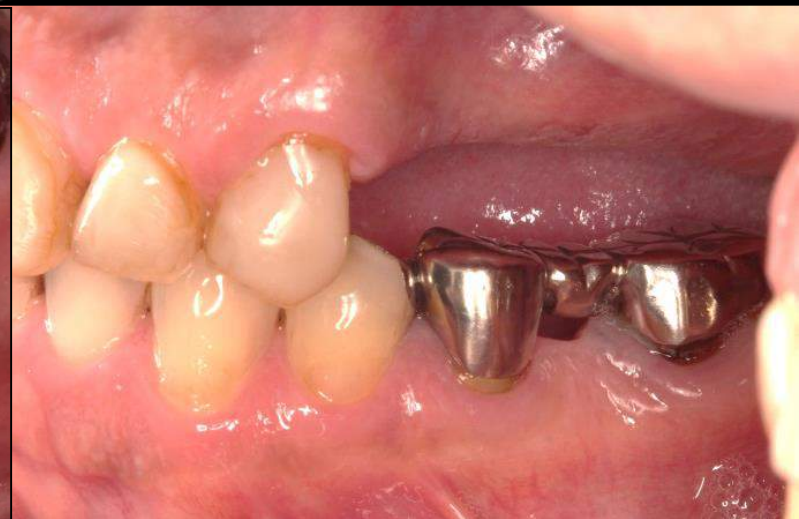

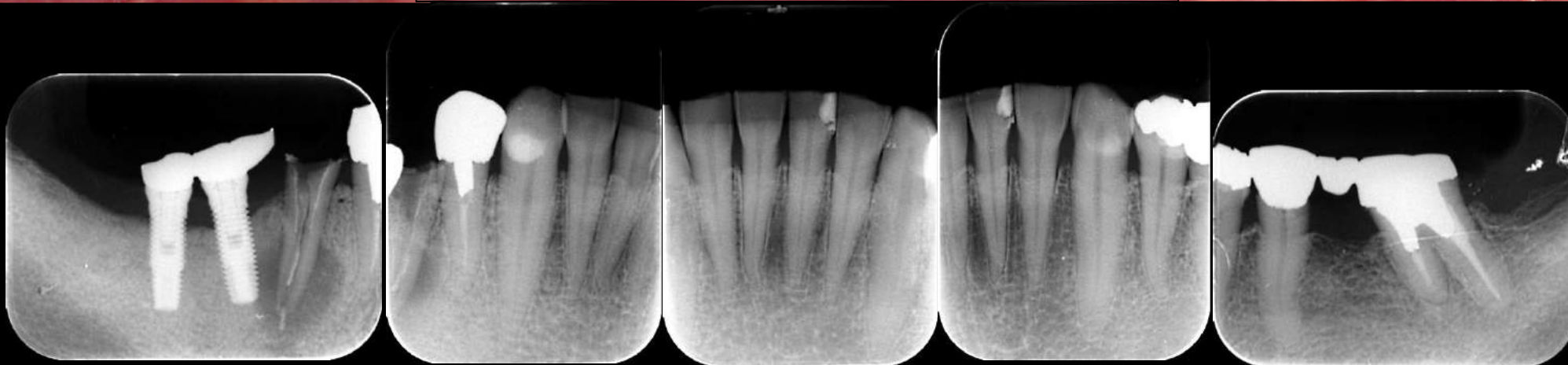

Yoshino Dental Clinic



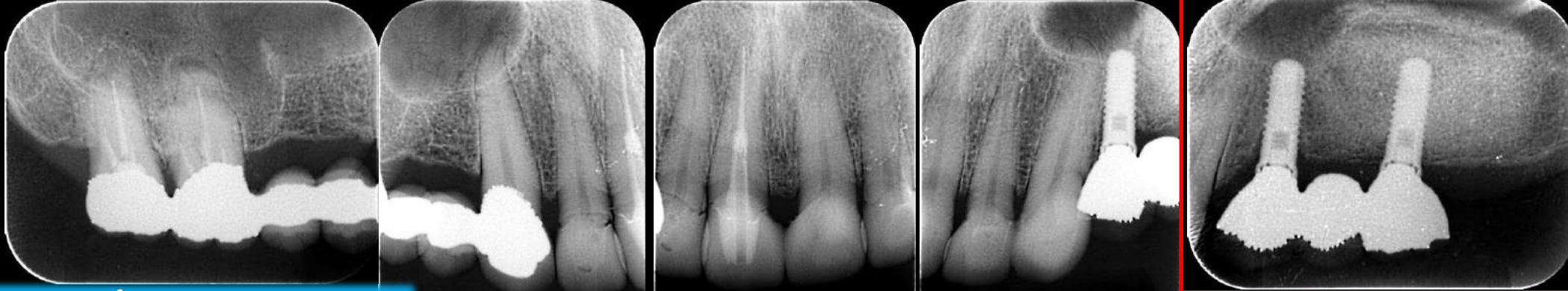

Final restoration 2014.12

